

# International Journal of Dentistry and Oral Science (IJDOS) ISSN: 2377-8075

## Commonly Prescribed Analgesics Post Surgical, Electrosurgical & Laser Gingivectomy/Gingivoplasty-A Retrospective Study

Research Article

Shreya Kothari<sup>1</sup>, Balaji Ganesh S<sup>2\*</sup>

- <sup>1</sup> Saveetha Dental College And Hospitals, Saveetha Institute Of Medical and Technical Sciences, Saveetha University, Chennai,600050, India.
- <sup>2</sup> Senior Lecturer, Department of Periodontics, Saveetha Dental College and Hospitals, Saveetha Institute Of Medical And Technical Sciences, Saveetha University, Chennai, India.

#### Abstract

Gingival overgrowth or enlargement is the increase in size of the gingiva. Various techniques like scalpel, electrosurgery, laser, cryosurgery are implemented in gingivectomy and gingivoplasty procedures. Analgesics of different types are prescribed postoperatively in order to reduce the pain. The aim of the study was to find the commonly prescribed analgesic. Data was obtained by reviewing 89,000 patient records and then tabulated. The sample size was 294 patients who underwent gingivectomy/gingivoplasty by any one of the three techniques. Data was imported to SPSS for statistical analysis. Descriptive statistics having frequency, percentage and correlation studies using chi-square tests were adopted. Commonly prescribed analgesics was found to be Zerodol P in surgical and electrosurgical technique. Laser technique showed a reduced usage of any analgesic itself and it was the most commonly used technique. Analgesics and types of technique showed a positive correlation (p value < 0.05) and it was statistically significant. Zerodol P (500 mg Paracetamol + 100 mg Aceclofenae) was the most commonly prescribed analgesic.

Keywords: Analgesic; Electrosurgical; Gingivectomy; Gingivoplasty; Laser; Surgical.

#### Introduction

Gingival overgrowth or enlargement is the increase in size of the gingiva. Gingivectomy is an operative procedure consisting of removal of soft tissue inorder to reduce the periodontal pocket or remove the overgrowth/inflammation [4]. Inflammation is caused because of multifactorial reasons which get aggravated due to plaque accumulation. It is because patients do not maintain their oral hygiene effectively [3]. Gingival enlargement associated with systemic diseases like leukemia, sarcoidosis, wegener's granulomatosis lead to recruitment and activation of neutrophils increasing with more plaque accumulation [2, 25]. Increased levels of Endothelin-1 has been found in patients with drug induced gingival enlargement [13, 14].

Gingivectomy can be performed by different methods or techniques such as scalpel, electrosurgical, laser or cryosurgery [20]. Each and every technique is associated with side effects and post operative measures which have to be followed. Proper clinical examination is required to assess the severity of the inflammation/

overgrowth. This can be graded as follows [34].

Grade 0 - No signs of gingival overgrowth

Grade 1 - overgrowth confined to interdental papilla

Grade 2 - involving the interdental papilla and marginal gingiva

Grade 3 - overgrowth covers 3/4th or more of the crown.

Periodontal therapy aims to eliminate the disease, maintenance of healthy dentition and focus on esthetic outcomes by soft tissues framing the dentition [35, 28, 27]. Gingivectomy procedure mainly seeks for dentogingival aesthetics and harmony [27]. (Pedron et al., 2010) It results in a good gingival contour for the patient, crown augmentation, remodelling of thick margins and elimination of hyperplasias [37, 8, 12, 32]. Changes occur due to imbalance in the connective tissue haemostasis which leads to increased ECM production [7]. Cytokines help in the recruitment of macrophages and neutrophils to amplify the inflammatory immune reaction [19]. The inflammatory mediators and tissue breakdown products can be detected in saliva, gingival tissues, GCF [36].

## \*Corresponding Author:

Balaji Ganesh S,

Senior Lecturer, Department of Periodontics, Saveetha Dental College and Hospitals, Saveetha Institute Of Medical And Technical Sciences, Saveetha University, Chennai, India. Tel: +91-9220713554

E-mail: balajaiganeshs.sdc@saveetha.com

Received: July 15, 2019 Accepted: August 10, 2019 Published: August 18, 2019

Citation: Shreya Kothari, Balaji Ganesh S. Commonly Prescribed Analgesics Post Surgical, Electrosurgical & Laser Gingivectomy/Gingivoplasty- A Retrospective Study. Int J Dentistry Oral Sci. 2019;S8:02:0012:61-65. doi: http://dx.doi.org/10.19070/2377-8075-S102-080012

Copyright: Balaji Ganesh S<sup>e</sup>2019. This is an open-access article distributed under the terms of the Creative Commons Attribution License, which permits unrestricted use, distribution and reproduction in any medium, provided the original author and source are credited.

Pain is the most common postoperative complication and differs from technique to technique. Commonly prescribed analgesics are Zerodol[100 mg Aceclofenac], Zerodol P [Paracetamol 500 mg + Aceclofenac 100 mg], Imol [Paracetamol 500mg + Ibuprofen 400mg], Imol plus [Ibuprofen 400 mg + Paracetamol 325 mg + Caffeine- Anhydrous 25 mg], Combiflam [Paracetamol 325 mg + Ibuprofen 400 mg], Dolo 650 [Paracetamol(Acetaminophen) 650 mg].

Lasers are the most ideal treatment option and in trend because of its various advantages. There is excellent haemostasis achieved, dry field operation and light contact of the fiber tip with tissue [6]. Various antimicrobials, antioxidants, anti collagenases and anti inflammatory agents have been tested in the management of periodontal problems [24]. Herbal products like Green tea, Triphala, Piperine are more preferred over conventional drugs because of increased safety margin and less side effects [25]. Successful treatment will lead to formation of new gingival connective tissue, restoration of bone and newly formed connective tissue fibers [21, 1, 30]. The aim of the study is to find the commonly prescribed analgesics in various techniques of Gingivectomy/Gingivoplasty. It also aims to assess the most common technique adopted for Gingivectomy/Gingivoplasty.

## Materials and Methodology

## **Study Setting**

This was a retrospective study of patients who had undergone Gingivectomy/Gingivoplasty. It revolved around a university setting study having patients visiting Saveetha Dental College and Hospitals, Chennai in between June 2019-April 2020. The approval for this study was given by the Institutional Ethical Com-

mittee (Ethical Approval Number - SDC/SIHEC/2020/DIAS-DATA/0619-0320).

#### **Data Collection and Tabulation**

The case records were obtained by reviewing 89,000 patient records to obtain data of patients who underwent the treatment and analyse. The sample size of this study was found to be 294 patients. After collection of data, it was tabulated with parameters - Name of the patient, Age, Gender, type of technique and the analgesic prescribed. The three types of technique which were being compared were- surgical/electrosurgical and laser.

#### Statistical Analysis

After further verification of data by an external reviewer, it was imported to the SPSS software by IBM for statistical analysis. Percentages, mean, Frequency of certain parameters were employed in the analysis. Chi-square test was used to detect the significance between method of technique and prescribed analgesic. p value less than 0.05 was considered to be statistically significant.

#### Result Discussion

The overall analysis involved 294 patients in which 148 (50.3%) were females and 146(49.7%) were males as shown in Figure 1. Three techniques namely, surgical, electrosurgical and laser were adopted. Laser was used more often (59.2%) followed by surgical technique (26.9%) as shown in Figure 2. The most commonly prescribed analgesic was found to be Zerodol-P (33%)( Figure 3). Other analgesics like Zerodol-SP, Imol, Imol plus Combiflam were also prescribed to some patients. Zerodol –P was common in Surgical and Electrosurgical technique. In case of laser technique

Figure 1. The graph represents the frequency distribution of gender variation of patients undergoing Gingivectomy/Gingivoplasty where X-axis denotes gender and Y-axis denotes frequency. Blue colour denotes females and males. The graph shows that both males(49.7%) and females(50.3%) have almost equal prevalence.

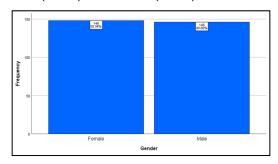

Figure 2. The graph represents the frequency distribution of type of technique adopted for patients undergoing Gingivectomy/Gingivoplasty where X-axis denotes type of technique and Y-axis denotes frequency. Brown colour denotes Electrosurgical technique, grey colour denotes Laser technique and mustard colour denotes Surgical technique. The graph shows that Laser is the most commonly used technique for Gingivectomy/Gingivoplasty(59.2%).

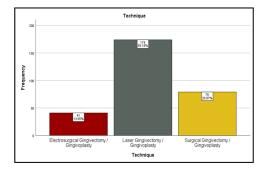

Figure 3. This graph represents frequency distribution of various analgesics prescribed for patients undergoing Gingivectomy/Gingivoplasty where X-axis denotes the Analgesics and Y-axis denotes the frequency. Indigo colour denotes the frequency for Combiflam prescribed to the patients, light green colour denotes Dolo-650, yellow denotes Imol, dark green denotes Imol plus, red denotes no analgesic prescribed, violet denotes Zerodol, black denotes Zerodol-P and brown denotes Zerodol-SP. The graph shows that Zerodol-P is the most commonly prescribed analgesic in Gingivectomy/Gingivoplasty(33%). 27.9% of the patients are not prescribed with any analgesic.

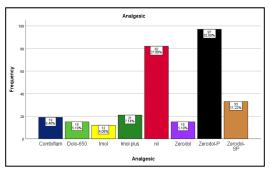

Table 1. This table shows the frequency and percentage distribution of various analgesics prescribed for patients undergoing Surgical technique of Gingivectomy/Gingivoplasty. In this technique, Zerodol P is the most commonly prescribed (54.4%) and Combiflam is the least common (1.3%).

	Frequency	Percentage (%)		
Combiflam	1	1.3		
Dolo 650	2	2.5		
Imol	5	6.3		
Imol plus	6	7.6		
Nil	1	1.3		
Zerodol	7	8.9		
Zerodol P	43	54.4		
Zerodol SP	14	17.7		
TOTAL	79	100.0		

Table 2. This table shows the frequency and percentage distribution of various analgesics prescribed for patients undergoing Electrosurgical technique of Gingivectomy/Gingivoplasty. Zerodol P is the most commonly prescribed analgesic (31.8%) and Imol & Imol plus account for the least commonly prescribed analgesic (2.3%) in this technique.

	Frequency	Percentage(%)		
Combiflam	6	13.6		
Dolo 650	2	4.5		
Imol	1	2.3		
Imol plus	1	2.3		
Nil	8	18.2		
Zerodol	6	13.6		
Zerodol P	14	31.8		
Zerodol SP	6	13.6		
TOTAL	44	100.0		

nique, there was no analgesic prescribed in 41.9% of the surgical technique cases followed by Zerodol-P with 22.9%. Table 4 shows the correlation between technique and analgesics done using chi-square test which showed a significance (p value <0.05).

Gingival enlargement can be caused due to multifactorial reasons. Few of the reasons being due to orthodontic treatment, drug induced, pathological, systemic disease associated etc [31, 5]. The ideal way to treat is associated with basic periodontal therapy, scaling, root planing and most importantly to obtain a healthy

gingival condition. Gingivectomy or gingivoplasty was performed for 50.3% females and 49.7% males as seen in Figure 1. Figure 2 shows the frequency of the Laser technique being the highest (59.2%), surgical technique (26.9%) and Electrosurgical technique accounting for 13.9%. It is suggested that both surgical and electrosurgical techniques show the same satisfactory results and is generally adopted as per patient-professional harmony. High frequency of laser technique adopted as shown in Figure 2 suggests that both surgical and electrosurgical technique is not commonly preferred over laser technique and it is more advantageous. It is

Table 3. This table shows the frequency and percentage distribution of various analysesics prescribed for patients undergoing Laser technique of Gingivectomy/Gingivoplasty. 41.9% of the patients who got treated by laser technique were not prescribed with any analysesic(Nil) followed by 22.9% for Zerodol P and least common as Zerodol (1.1%).

	Frequency	Percentage(%)		
Combiflam	13	7.3		
Dolo 650	12	6.7		
Imol	6	3.4		
Imol plus	16	8.9		
Nil	75	41.9		
Zerodol	2	1.1		
Zerodol P	41	22.9		
Zerodol SP	14	7.8		
TOTAL	179	100.0		

Table 4. This table shows the correlation of analgesic prescribed and technique used for patients undergoing Gingivectomy/Gingivoplasty treatment - Chi-square test- significant relation- (p value < 0.05).

		TECHNIQUE				
		Electrosurgical	Laser	Surgical	TOTAL	
ANALGESIC	Combiflam	5	13	1	19	
	Dolo 650	2	11	2	15	
	Imol	1	6	5	12	
	Imol plus	1	14	6	21	
	Nil	8	73	1	82	
	Zerodol	6	2	7	15	
	Zerodol P	13	41	43	97	
	Zerodol SP	5	14	14	33	
TOTAL		41	174	79	294	
Pearson Chi-square - Significance - 0.000						

Figure 4. This graph represents the association of various Analgesics prescribed and technique used for patients undergoing Gingivectomy/Gingivoplasty treatment where X-axis denotes Analgesics and Y-axis denotes the technique adopted. Brown colour denotes Electrosurgical technique, grey colour denotes Laser technique and mustard colour denotes Surgical technique. It is shown from the graph that Zerodol P is the most commonly prescribed analgesic in all the 3 techniques. Laser technique shows that 24.83% of the patients are not prescribed with any analgesic. Chi-square test shows a significant relation - p value - 0.000 (< 0.05).

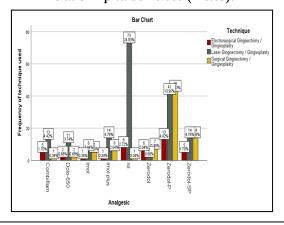

better absorbed by the tissues and removes gingival soft tissue with ease without causing deep burns [9, 2]. It also has the capacity to transform an infected area into a sterile wound accompanied with little scar formation, no surgical cementation, minimal post operative swelling, uncomplicated wound healing [17] and mild pain existing only for a few seconds after surgery.

This is the reason that explains that 41.9% of Laser Gingivectomy/Gingivoplasty had no or reduced analgesic prescribed post treatment as shown in Table 3. This is in concordance with another study by Marogiannis et al who said that laser technique helps in reducing the use of analgesics and reoccurrence of gingival en-

largement too [16]. Whereas, in surgical and electrosurgical technique, Zerodol P was the most commonly prescribed analgesic as shown in Table 1 and 2. This is because conventional surgical technique causes more surgical trauma, bleeding and postoperative pain [15, 20].

Current findings of dental research suggest that NSAIDS decrease the inflammation of gingiva and the resorption of alveolar bone (29.11).Zerodol P [Paracetamol 500 mg + Aceclofenac 100 mg] is considered to be the most common and standard drug as shown in Table 4 and Figure 4 and this combination is proven to have a high success rate [10]. Aceclofenac has a higher and faster potent effect, interferes with neutrophil adhesion to endothelium showing excellent anti inflammatory profile. The combination of aceclofenac, paracetamol and chlorzoxazone is emerging as one the widely prescribed combinations in a single dosage form [33]. The limitations of present study is that it involves a small sample size and single centered. Therefore, more extensive research is to be done in this field involving a larger population. Newer concept and pain assessment scales have to be encouraged in order to assess the levels of pain, reduce complications postsurgically as only prescribing analgesics and knowing subjectively wouldn't be enough to come to a final conclusion.

#### Conclusion

Within the limitations of the study, Zerodol P [Paracetamol 500 mg + Aceclofenac 100 mg] is the most commonly prescribed analgesic post surgical and electrosurgical Gingivectomy/Gingivo-plasty. The most common technique adopted was found to be the Laser technique which showed minimal usage of analgesics.

## **Author Contribution**

Shreya Kothari contributed in the concept design of the study, sequence alignment, statistical analysis and drafted the manuscript. Dr. Balaji Ganesh participated in the design & coordination of the study, statistical framework, manuscript drafting and proof-reading. All authors read and approved the final manuscript.

## References

- [1]. Avinash K, Malaippan S, Dooraiswamy JN. Methods of Isolation and Characterization of Stem Cells from Different Regions of Oral Cavity Using Markers: A Systematic Review. Int J Stem Cells. 2017 May 30;10(1):12-20. Pubmed PMID: 28531913.
- [2]. Carranza FA. Clinical Periodontology. W.B. Saunders Company.1996. Available at: https://books.google.com/books/about/Clinical\_Periodontology.html?hl=&id=kdZpAAAAMAAJ.
- [3]. Carranza FA, Hogan EL. 'Gingival Enlargement'. Carranza's Clinical Periodontology. 2012. pp. 84–96.
- [4]. Dongari A, McDonnell HT, Langlais RP. Drug-induced gingival overgrowth. Oral Surg Oral Med Oral Pathol. 1993 Oct;76(4):543-8. Pubmed PMID: 8233439.
- [5]. Faria GJ. 'The Importance of Multidisciplinary Planning for Gingival Smile Correction: Clinical Case Report '.Revista da Faculdade de Odontologia de Lins.2015. pp. 61–65. doi: 10.15600/2238-1236/fol.v25n1p61-65.
- [6]. Fornaini C, Rocca JP, Bertrand MF, Merigo E, Nammour S, Vescovi P. Nd:YAG and diode laser in the surgical management of soft tissues related to orthodontic treatment. Photomed Laser Surg. 2007 Oct;25(5):381-92. Pubmed PMID: 17975951.
- [7]. Gagliano N, Moscheni C, Dellavia C, Torri C, Stabellini G, Ferrario VF, et al. Effect of cyclosporin A on human gingival fibroblast collagen turnover in relation to the development of gingival overgrowth: an in vitro study. Biomed Pharmacother. 2004 May;58(4):231-8. Pubmed PMID: 15183848.
- [8]. Garbin CA. S. 'Lexical analysis of the Dental Code of Ethics'. Revista de

- Odontologia da UNESP,2018. pp. 79–84. doi: 10.1590/1807-2577.11617. 9]. Goldman HM. 'Gingivectomy'.Oral Surgery, Oral Medicine, Oral Pathology.1951. pp. 1136–1157. doi: 10.1016/0030-4220(51)90071-0.
- [10]. Ianiro SR, Jeansonne BG, McNeal SF, Eleazer PD. The effect of preoperative acetaminophen or a combination of acetaminophen and Ibuprofen on the success of inferior alveolar nerve block for teeth with irreversible pulpitis. Journal of endodontics. 2007 Jan 1;33(1):11-4.
- [11]. Joshi D, Garg T, Goyal AK, Rath G. Advanced drug delivery approaches against periodontitis. Drug delivery. 2016 Feb 12;23(2):363-77.
- [12]. Kavarthapu A, Thamaraiselvan M. Assessing the variation in course and position of inferior alveolar nerve among south Indian population: A cone beam computed tomographic study. Indian Journal of Dental Research. 2018 Jul 1;29(4):405.
- [13]. Khalid W, Vargheese SS, Lakshmanan R, Sankari M, Jayakumar ND. Role of endothelin-1 in periodontal diseases: A structured review. Indian Journal of Dental Research. 2016 May 1;27(3):323.
- [14]. Khalid W, Varghese SS, Sankari M, Jayakumar ND. Comparison of serum levels of endothelin-1 in chronic periodontitis patients before and after treatment. Journal of Clinical and Diagnostic Research: Jcdr. 2017 Apr;11(4):ZC78.
- [15]. Kravitz ND, Kusnoto B. Soft-tissue lasers in orthodontics: an overview. American journal of orthodontics and dentofacial orthopedics. 2008 Apr 1;133(4):S110-4.
- [16]. Mavrogiannis M, Ellis JS, Seymour RA, Thomason JM. The efficacy of three different surgical techniques in the management of drug-induced gingival overgrowth. J Clin Periodontol. 2006 Sep;33(9):677-82. Pubmed PMID: 16856895.
- [17]. Mavrogiannis M, Thomason JM, Seymour RA. Lasers in periodontology. Dental update. 2004 Nov 2;31(9):535-47.
- [18]. Peres MM, Lima Filho TS, IJZ BI, Gomes MA. Gingivectomy Approaches: A Review. Int J Oral Dent Health. 2019;5:099.
- [19]. Mootha A, Malaiappan S, Jayakumar ND, Varghese SS, Toby Thomas J. The effect of periodontitis on expression of interleukin-21: a systematic review. International journal of inflammation. 2016 Jan 1;2016.
- [20]. Elif ÖN. Comparison of gingivectomy procedures for patient satisfaction: conventional and diode laser surgery. Selcuk Dental Journal. 2017;4(1):6-9.
- [21]. Panda S, Jayakumar ND, Sankari M, Varghese SS, Kumar DS. Platelet rich fibrin and xenograft in treatment of intrabony defect. Contemporary clinical dentistry. 2014 Oct;5(4):550.
- [22]. Pedron, IG. Gingival Smile: Resective Surgery Supporting Dental Aesthetics'.2010. pp. 87–95. doi: 10.15603/2176-1000/odonto.v18n35p87-95.
- [23]. Priyanka S, Kaarthikeyan G, Nadathur JD, Mohanraj A, Kavarthapu A. Detection of cytomegalovirus, Epstein–Barr virus, and Torque Teno virus in subgingival and atheromatous plaques of cardiac patients with chronic periodontitis. Journal of Indian Society of Periodontology. 2017 Nov;21(6):456.
- [24]. RAMAMURTHY J. COMPARISON OF EFFECT OF HIORA MOUTH-WASH VERSUS CHLORHEXIDINE MOUTHWASH IN GINGIVITIS PATIENTS: A CLINICAL TRIAL. Asian J Pharm Clin Res. 2018;11(7):84-8.
- [25]. Ramesh A, Varghese SS, Jayakumar ND, Malaiappan S. Chronic obstructive pulmonary disease and periodontitis—unwinding their linking mechanisms. journal of oral biosciences. 2016 Feb 1;58(1):23-6.
- [26]. Ramesh A, Varghese SS, Doraiswamy JN, Malaiappan S. Herbs as an antioxidant arsenal for periodontal diseases. J Intercult Ethnopharmacol. 2016 Jan 27;5(1):92-6. Pubmed PMID: 27069730.
- [27]. Ramesh A, Vellayappan R, Ravi S, Gurumoorthy K. Esthetic lip repositioning: A cosmetic approach for correction of gummy smile A case series. J Indian Soc Periodontol. 2019 May-Jun;23(3):290-294. Pubmed PMID: 31143013.
- [28]. Ramesh A, Ravi S, Kaarthikeyan G. Comprehensive rehabilitation using dental implants in generalized aggressive periodontitis. J Indian Soc Periodontol. 2017 Mar-Apr;21(2):160-163. Pubmed PMID: 29398863.
- [29]. Rang HP, Dale MM. Rang and Dale's pharmacology. Elsevier Brasil; 2007. pp. 588–609.
- [30]. Ravi S, Malaiappan S, Varghese S, Jayakumar ND, Prakasam G. Additive Effect of Plasma Rich in Growth Factors With Guided Tissue Regeneration in Treatment of Intrabony Defects in Patients With Chronic Periodontitis: A Split-Mouth Randomized Controlled Clinical Trial. Journal of periodontology. 2017 Sep;88(9):839-45.
- [31]. Resende TD. Revista Portuguesa de Estomatologia, Medicina Dentária e Cirurgia Maxilofacial. pp. e53–e54. doi: 10.1016/j.rpemd.2013.12.122.
- [32]. Santos CML. Dos.RESTORATION OF THE PERIODONTAL BIO-LOGICAL SPACE: A CASE REPORT.International Journal of Science Dentistry. 2018. doi: 10.22409/ijosd.v1i49.396.
- [33]. Garg G, Saraf S, Saraf S. Simultaneous estimation of aceclofenac, paracetamol and chlorzoxazone in tablets. Indian journal of pharmaceutical sciences. 2007;69(5):692.

- [34]. Shankar BS, T R, S NM, Reddy PS, Saritha G, Reddy JM. Chronic inflammatory gingival overgrowths: laser gingivectomy & gingivoplasty. J Int Oral Health. 2013 Feb;5(1):83-7. Pubmed PMID: 24155582.
- [35]. Thamaraiselvan M, Elavarasu S, Thangakumaran S, Gadagi JS, Arthie T. Comparative clinical evaluation of coronally advanced flap with or without platelet rich fibrin membrane in the treatment of isolated gingival recession. J Indian Soc Periodontol. 2015 Jan-Feb;19(1):66-71. Pubmed PMID: 25810596.
- [36]. Varghese SS, Thomas H, Jayakumar ND, Sankari M, Lakshmanan R. Estimation of salivary tumor necrosis factor-alpha in chronic and aggressive periodontitis patients. Contemp Clin Dent. 2015 Sep;6(Suppl 1):S152-6. Pubmed PMID: 26604566.
- [37]. Vieira TR, de Castro A. Péret, A, Filho LAP. 'Periodontal changes associated with systemic diseases in children and adolescents'. Revista Paulista de Pediatria, 2010. pp. 237–243. doi: 10.1590/s0103-05822010000200017.