Research Article



International Journal of Dentistry and Oral Science (IJDOS) ISSN: 2377-8075

Prevalence of Ellis Class III in Patients Above 16 Years

Nivetha G1, Anjaneyulu K2*, Arvind S3

¹Saveetha Dental College and Hospitals, Saveetha Institute of Medical and Technical Sciences(SIMATS), Saveetha University, Chennai 600077, Tamil Nadu, India.

²Reader, Department of Conservative Dentistry and Endodontics, Saveetha Dental College and Hospitals, Saveetha Institute of Medical and Technical Sciences(SIMATS), Saveetha University, Chennai 600077, Tamil Nadu, India.

³Reader, Department of Orthodontics, Saveetha Dental College and Hospitals, Saveetha Institute of Medical and Technical Sciences(SIMATS), Saveetha University, Chennai 600077, Tamil Nadu, India.

Abstract

Trauma to the anterior teeth is seen in children and adolescents. It has an intense effect on the individual's appearance, function and speech. Trauma occurs due to their eruptive position and protrusion during eruption. The aim of this study is to find out the number of Ellis class III in patients above 16 years who are visiting University in Chennai. A retrospective study was carried out in University in Chennai between July 2019-March 2020. The data were collected from patients records analysed from the data of 86000 patients between June 2019 - March 2020 and entered in Excel sheet. Statistical Analysis was done using SPSS software. A chi square test was done between age and teeth number and gender and teeth number. The results were formulated in tables and graphs. The results showed that totally 378 patients were reported with ellis class III. Out of 378 patients, 260 were males while 118 were females.17-27 age group had highly reported with ellis class III is about 42.6%. The study concludes that the 17-27 age group had a higher prevalence rate of ellis class III. Maxillary central incisors are most commonly affected with ellis class III.

Keywords: Age; Ellis Class III; Gender; Trauma; Teeth Number.

Introduction

Traumatic dental injuries are considered to be an important issue due to its high prevalence, mainly in areas of social privation [1].They have a strong impact on children's and adolescents life quality because they cause physical and emotional distress and in children also might have a high negative impact on social relationships. One of the greatest assets a person can have is a smile that shows beautiful and natural teeth. An untreated fracture of an anterior tooth can affect the behaviour of individuals. Trauma to anterior teeth is undesirable and treating the fracture brings beneficial, confident levels to the individuals [2].The main etiological factors are falls, fight and road accidents and during sports. These factors are associated with biological, socioeconomic, physiological and behaviour of individuals [3]. The predisposing dental risk factors include increased mucosal overjet, open bite, protrusion and lip competence [4]. ity of dental injuries involve anterior teeth, especially the maxillary incisors because of the exposed position in the dental arch [6]. Studies reported frequencies ranging from 9.4%-41.6% in primary dentition [7]. Traumatic injuries in permanent teeth have been reported to have a prevalence rate between "6.1%-58.6%." Dental trauma to the permanent dentition can lead to clinical complications and its management may considerably challenge a practitioner [8].Traumatic dental fractures are divided into various categories based on the Ellis classification system. Under Ellis classification, there are 9 classes. Ellis class III denotes fracture involving enamel, dentin and pulp.

Treatment suggestions for ellis class III is root canal treatment followed by crown placement. The root canal treatment is common in dental practice. The main indications of rct are irreversible pulpitis and necrosis of pulp caused by dental caries or dental trauma [9]. Successful endodontic treatment depends on diagnosis and adequate mechanical preparation [10] of the pulp space for restoration [11, 12] .The efficacy of diagnostic aids plays an

It is a dental emergency situation in young patients [5]. The major-

 *Corresponding Author: Anjaneyulu K, Reader, Department of Conservative Dentistry and Endodontics, Saveetha Dental College and Hospitals, Saveetha Institute of Medical and Technical Sciences(SIMATS), Saveetha University, 162, PH Road, Chennai 600077, Tamil Nadu, India. Tel: +91 9566151527
E-mail: kanjaneyulu.sdc@saveetha.com
Received: July 30, 2021
Accepted: August 11, 2021
Published: August 18, 2021

Citation: Nivetha G, Anjaneyulu K, Arvind S. Prevalence of Ellis Class III in Patients Above 16 Years. Int J Dentistry Oral Sci. 2021;8(8):4054-4058. doi: http://dx.doi.org/10.19070/2377-8075-21000828

Copyright: Anjaneyulu K[©]2021. This is an open-access article distributed under the terms of the Creative Commons Attribution License, which permits unrestricted use, distribution and reproduction in any medium, provided the original author and source are credited. important in treatment plan [13]. Irrigants play an important role in debridement and disinfection of the root canal space [14, 15]. Removal of the microbial organisms from the root canal system is a prerequisite for the successful outcome of any root canal treatment is can be achieved by using intracanal medicaments [16]. Postoperative pain is common sensation after endodontic treatment [17]. The incidence of postoperative pain was reported to range from 3% to 58%(18). Previously our team has a rich experience in working on various research projects across multipledisciplines [19, 33]. Now the growing trend in this area motivated us to pursue this project.

The aim of the study is to find out the number of Ellis class III patients above 16yrs.

Materials and Methods

Study Population:

A retrospective study was carried out in patients who visited University in Chennai with ellis class III fracture. The data were collected from patients records between June 2019-March 2020. The data contains details of patients, intraoral photographs and treatment being done.

Inclusion Criteria:

Patients above 16 years. Ellis class III.

Exclusion Criteria:

Patient below 16 years. Other Ellis class fracture.

Sample Size:

Sample size was the total number of patients who visited the University in Chennai with ellis class III fracture. Their distributions according to age, gender, teeth injured are recorded.

Ethical Approval:

Ethical clearance was obtained from the Institutional Ethical Committee and Scientific Review Board (SRB) of University in Chennai. SDC/SIHEC/2020/DIASDATA/0619-0320.

Data Analysis:

The data collected were entered in Excel sheet and subjected to statistical analysis using SPSS software. Descriptive statistics was done i.e. frequency and cross tabulation. A chi square test was done between age and teeth number, gender and teeth number. Mean and standard deviation was done for age and gender. Independent variables are age and gender while dependent variables is teeth number. The level of significance was p<0.05.

Results & Discussion

Traumatic dental injury is not a result of disease but a consequence of certain factors that will accumulate throughout life if not properly treatment.

Our aim of this study is to find out the number of Ellis class III above 16 years who visiting Saveetha Dental College. Totally, 378 patients were reported with ellis class III. Out of 378 patients, about 68.8% were males and 31.2% were females. Increased frequency was found to be among males than females which was 68.8%.Similar result were found in different geographical location conducted by Veera kishore et al., [1].(Graph1).

The highest frequency of Ellis class III were found in the 17-27 age group about 42.6% and lowest were found in above 47 years

Graph 1: Bar chart showing distribution of study population based on gender across the scale of patient scale. X-axis represents gender and Y-axis represents patients count. It shows that male patients (68.78%) highly reported with Ellis class III when compared to female patients (31.22%).

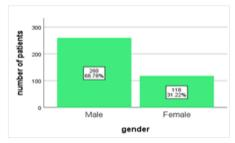

Graph 2: Bar chart showing the distribution of study population based on gender across the scale of patient count in the y-axis and age group in the x-axis. From the graph we found that higher prevalence of ellis class III seen in the 17-27 age group (42.59%) followed by 27-37 age group (22.22%) and least one is 47-67 age group (9.26%).

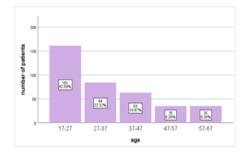

Graph 3: This graph represents the association between teeth number and age group where blue colour denotes 17-27 age group, red colour denotes 27-37, green colour denotes 37-47, orange colour denotes 47-57 and yellow colour denotes 57-67. X-axis represents teeth number and Y-axis represents number of patients. It shows that maxillary central incisors were most commonly affected with ellis class III in the age group 18-27. Male and female patients were had ellis class III fracture mostly in maxillary central incisors. P value<0.005, significant (Chi-square test)

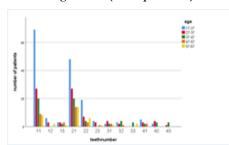

Graph 4: This graph represents the association between teeth number and gender where blue colour denotes female and red colour denotes male. X-axis represents teeth number and Y-axis represents number of patients. It shows that male and female patients had ellis class III fracture mostly in maxillary central incisors. P value<0.005, significant (Chi-square test).

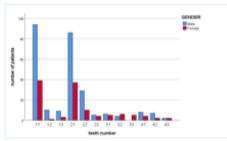

Table 1. Shows chi square test between teeth number and age which was found to be highly significant.

	Value	df	Asymptotic
			Significance
			(2-sided)
Pearson	61.981ª	44	0.038
Chi square test			
Likelihood Ratio	64.973	44	0.021
N of Valid Cases	378		

a. 45 cells (75.0%) have expected count less than 5. The minimum expected count is 0.37.

Table 2. Shows chi square test between teeth number and gender which was found to be highly significant.

	Value	df	Asymptotic
			Significance
			(2-sided)
Pearson	21.253ª	11	0.031
Chi square test			
Likelihood Ratio	22.026	11	0.024
N of Valid Cases	378		

a. 11 cells (45.8%) have expected count less than 5. The minimum expected count is 1.25.

about 9.3%.(graph 2).17- 27 age group had highly reported with ellis class III in maxillary central incisors were found to be statistically significant. (graph 3,table 1).t Males were frequently reported with ellis class III in maxillary central incisors were found to be statistically significant (graph 4,table 2).

A study done in Indore among 8-11 years old school children concluded that 68.38% boys experienced dental trauma injuries which was accordance with present study showed males were highly reported with ellis class III fracture about 68.8% which is similar to our present study [34]. A study done among 5-16 years old children, concluded that prevalence of traumatic dental injuries was found highly in males about 59.2% similar results was found in our present study with male predominance about 68.8%.[35]. A study done in India among adolescents concludes that prevalence of ellis class III fracture were founded to be 13.20%.[36]. A study done in University of Alberta among patients visiting emergency clinic concludes that prevalence of ellis class III fracture found to be 6.7%(37) Our institution is passionate about high quality evidence based research and has excelled in various fields [38-48]. We hope this study adds to this rich legacy.

Limitations

The main limitation of this study was limited geographic location and confined to specific sample size. This can be corrected by inclusion of patients from different states, different universities to obtain more results.

Conclusion

The aim of this study is to find out ellis class III patients above 16 years who visiting University in Chennai. Within this limitation of this study, Males were frequently reported with ellis class III when compared to females.17-27 age group were highly reported with ellis class III. Maxillary central incisors are most commonly affected with ellis class III because of their eruptive position and protrusion. Management of patients with anterior tooth fracture provides greater challenge to clinicians both from functional and esthetic perceptive.

References

- Reddy KV, Kumar KN, Venkatasubramanian R, Togaru H, Kannakiah S, Reddy R. Incidence of traumatic dental injuries in children aged 3–18 years in Tirupathi. Int. J. Pedod. Rehabil. 2017 Jul 1;2(2):73.
- [2]. Prasad S, Tandon S, Pahuja M, Wadhawan A. Prevalence of traumatic dental injuries among school going children in Farukhnagar, district Gurgaon. Int J Sci Study. 2014;2(2):44-9.
- [3]. Gutmann JL, Gutmann MS. Cause, incidence, and prevention of trauma to teeth. Dent Clin North Am. 1995 Jan 1;39(1):1-13.
- [4]. Bendo CB, Vale MP, Figueiredo LD, Pordeus IA, Paiva SM. Social vulnerability and traumatic dental injury among Brazilian schoolchildren: a population-based study. Int J Environ Res Public Health. 2012 Dec;9(12):4278-91.Pubmed PMID: 23330221.
- [5]. Hegde MN, Sajnani AR. Prevalence of permanent anterior tooth fracture due to trauma in South Indian population. Eur J Gen Dent. 2015 May 1;4(2):87.
- [6]. Macedo GV, Diaz PI, DE O. FERNANDES CA, Ritter AV. Reattachment of anterior teeth fragments: a conservative approach. J Esthet Restor Dent. 2008 Feb;20(1):5-18.
- [7]. Norton E, O'Connell AC. Traumatic dental injuries and their association with malocclusion in the primary dentition of Irish children. Dent Traumatol. 2012 Feb;28(1):81-6.Pubmed PMID: 21794080.
- [8]. Glendor U. Aetiology and risk factors related to traumatic dental injuriesa review of the literature. Dent Traumatol. 2009 Feb;25(1):19-31.Pubmed PMID: 19208007.
- [9]. Teja KV, Ramesh S, Priya V. Regulation of matrix metalloproteinase-3 gene expression in inflammation: A molecular study. J Conserv Dent [Internet]. 2018 Nov; 21 (6): 592–6.
- [10]. Hussainy SN, Nasim I, Thomas T, Ranjan M. Clinical performance of resinmodified glass ionomer cement, flowable composite, and polyacid-modified resin composite in noncarious cervical lesions: One-year follow-up. J Conserv Dent. 2018 Sep-Oct;21(5):510-515.Pubmed PMID: 30294112.
- [11]. Ramanathan S, Solete P. Cone-beam Computed Tomography Evaluation of Root Canal Preparation using Various Rotary Instruments: An in vitro Study. J. Contemp. Dent. Pract. 2015 Nov 1;16(11):869-72.
- [12]. Nandakumar M, Nasim I. Comparative evaluation of grape seed and cranberry extracts in preventing enamel erosion: An optical emission spectrometric analysis. J Conserv Dent. 2018 Sep-Oct;21(5):516-520.Pubmed PMID: 30294113.
- [13]. Janani K, Palanivelu A, Sandhya R. Diagnostic accuracy of dental pulse oximeter with customized sensor holder, thermal test and electric pulp test for the evaluation of pulp vitality: an in vivo study. Braz. Dent. Sci. 2020 Jan 31;23(1):8.

- [14]. Noor SS. Chlorhexidine: Its properties and effects.Res J Pharm Technol. 2016;9(10):1755-60.
- [15]. Teja KV, Ramesh S. Shape optimal and clean more. Saudi Endod. J. 2019 Sep 1;9(3):235.
- [16]. Manohar MP, Sharma S. A survey of the knowledge, attitude, and awareness about the principal choice of intracanal medicaments among the general dental practitioners and nonendodontic specialists. Indian J Dent Res. 2018 Nov-Dec;29(6):716-720.Pubmed PMID: 30588997.
- [17]. Siddique R, Sureshbabu NM, Somasundaram J, Jacob B, Selvam D. Qualitative and quantitative analysis of precipitate formation following interaction of chlorhexidine with sodium hypochlorite, neem, and tulsi. J Conserv Dent. 2019 Jan-Feb;22(1):40-47.Pubmed PMID: 30820081.
- [18]. Ramamoorthi S, Nivedhitha MS, Divyanand MJ. Comparative evaluation of postoperative pain after using endodontic needle and EndoActivator during root canal irrigation: A randomised controlled trial. Aust Endod J. 2015 Aug;41(2):78-87.Pubmed PMID: 25195661.
- [19]. Jain AR. Prevalence of partial edentulousness and treatment needs in rural population of South India. World J Dent. 2017 Jun;8(3):213-7.
- [20]. Varghese SS, Ramesh A, Veeraiyan DN. Blended Module-Based Teaching in Biostatistics and Research Methodology: A Retrospective Study with Postgraduate Dental Students. J Dent Educ. 2019 Apr;83(4):445-450.Pubmed PMID: 30745352.
- [21]. Ashok V, Ganapathy D. A geometrical method to classify face forms. J Oral Biol Craniofac Res. 2019 Jul 1;9(3):232-5.
- [22]. Padavala S, Sukumaran G. Molar incisor hypomineralization and its prevalence. Contemp Clin Dent. 2018 Sep;9(Suppl 2):S246-50.
- [23]. Ke Y, Al Aboody MS, Alturaiki W, Alsagaby SA, Alfaiz FA, Veeraraghavan VP, et al. Photosynthesized gold nanoparticles from Catharanthus roseus induces caspase-mediated apoptosis in cervical cancer cells (HeLa). Artif Cells Nanomed Biotechnol. 2019 Dec;47(1):1938-1946.Pubmed PMID: 31099261.
- [24]. Ezhilarasan D. Oxidative stress is bane in chronic liver diseases: Clinical and experimental perspective. Arab J Gastroenterol. 2018 Jun;19(2):56-64.Pubmed PMID: 29853428.
- [25]. Krishnan RP, Ramani P, Sherlin HJ, Sukumaran G, Ramasubramanian A, Jayaraj G, et al. Surgical Specimen Handover from Operation Theater to Laboratory: A Survey. Ann Maxillofac Surg. 2018 Jul-Dec;8(2):234-238. Pubmed PMID: 30693238.
- [26]. Ezhilarasan D, Sokal E, Najimi M. Hepatic fibrosis: It is time to go with hepatic stellate cell-specific therapeutic targets. Hepatobiliary Pancreat Dis Int. 2018 Jun;17(3):192-197.Pubmed PMID: 29709350.
- [27]. Pandian KS, Krishnan S, Kumar SA. Angular photogrammetric analysis of the soft-tissue facial profile of Indian adults. Indian J Dent Res. 2018 Mar 1;29(2):137-43.
- [28]. Ramamurthy JA, Mg V. Comparison of effect of Hiora mouthwash versus Chlorhexidine mouthwash in gingivitis patients: A clinical trial. Asian J Pharm Clin Res. 2018 Jul 7;11(7):84-8.
- [29]. Gupta P, Ariga P, Deogade SC. Effect of Monopoly-coating Agent on the Surface Roughness of a Tissue Conditioner Subjected to Cleansing and Disinfection: A Contact Profilometric In vitro Study. Contemp Clin Dent. 2018 Jun;9(Suppl 1):S122-S126.Pubmed PMID: 29962776.
- [30]. Vikram NR, Prabhakar R, Kumar SA, Karthikeyan MK, Saravanan R. Ball Headed Mini Implant. J Clin Diagn Res. 2017 Jan;11(1):ZL02-3.
- [31]. Paramasivam A, Vijayashree Priyadharsini J, Raghunandhakumar S. N6adenosine methylation (m6A): a promising new molecular target in hypertension and cardiovascular diseases. Hypertens Res. 2020 Feb;43(2):153-154.Pubmed PMID: 31578458.
- [32]. Palati S, Ramani P, Shrelin HJ, Sukumaran G, Ramasubramanian A, Don KR, et al. Knowledge, Attitude and practice survey on the perspective of oral lesions and dental health in geriatric patients residing in old age homes. Indian J Dent Res. 2020 Jan-Feb;31(1):22-25.Pubmed PMID: 32246676.
- [33]. Samuel SR, Acharya S, Rao JC. School Interventions-based Prevention of Early-Childhood Caries among 3-5-year-old children from very low socioeconomic status: Two-year randomized trial. J Public Health Dent. 2020 Jan;80(1):51-60.Pubmed PMID: 31710096.
- [34]. Juneja P, Kulkarni S, Raje S. Prevalence of traumatic dental injuries and their relation with predisposing factors among 8-15 years old school children of Indore city, India. Clujul Med. 2018 Jul;91(3):328-335.Pubmed PMID: 30093813.
- [35]. Das M, Reddy LV, Singh S. Prevalence of traumatic dental injuries among 5–16-year-old children and knowledge of teachers in the management of traumatic dental injuries. J. Indian Assoc. Public Health Dent. 2019 Oct 1;17(4):328.
- [36]. Goyal N, Singh S, Mathur A, Makkar DK, Aggarwal VP, Sharma A, et al. Traumatic Dental Injuries Prevalence and their Impact on Self-esteem among Adolescents in India: A Comparative Study. J Clin Diagn Res. 2017 Aug;11(8):ZC106-ZC110.Pubmed PMID: 28969286.

- [37]. Alkhadra T, Preshing W, El-Bialy T. Prevalence of Traumatic Dental Injuries in Patients Attending University of Alberta Emergency Clinic. Open Dent J. 2016 Jun 15;10:315-21.Pubmed PMID: 27398104.
- [38]. Vijayashree Priyadharsini J. In silico validation of the non-antibiotic drugs acetaminophen and ibuprofen as antibacterial agents against red complex pathogens. J Periodontol. 2019 Dec;90(12):1441-1448.Pubmed PMID: 31257588.
- [39]. Pc J, Marimuthu T, Devadoss P, Kumar SM. Prevalence and measurement of anterior loop of the mandibular canal using CBCT: A cross sectional study. Clin Implant Dent Relat Res. 2018 Apr 6;20(4):531-4.
- [40]. Ramesh A, Varghese S, Jayakumar ND, Malaiappan S. Comparative estimation of sulfiredoxin levels between chronic periodontitis and healthy patients
 A case-control study. J Periodontol. 2018 Oct;89(10):1241-1248.Pubmed PMID: 30044495.
- [41]. Ramadurai N, Gurunathan D, Samuel AV, Subramanian E, Rodrigues SJ. Effectiveness of 2% Articaine as an anesthetic agent in children: randomized controlled trial. Clin Oral Investig. 2019 Sep;23(9):3543-50.
- [42]. Sridharan G, Ramani P, Patankar S, Vijayaraghavan R. Evaluation of salivary metabolomics in oral leukoplakia and oral squamous cell carcinoma. J Oral Pathol Med. 2019 Apr;48(4):299-306.
- [43]. Ezhilarasan D, Apoorva VS, Ashok Vardhan N. Syzygium cumini extract induced reactive oxygen species-mediated apoptosis in human oral squamous carcinoma cells. J Oral Pathol Med. 2019 Feb;48(2):115-121.Pubmed

PMID: 30451321.

- [44]. Mathew MG, Samuel SR, Soni AJ, Roopa KB. Evaluation of adhesion of Streptococcus mutans, plaque accumulation on zirconia and stainless steel crowns, and surrounding gingival inflammation in primary molars: randomized controlled trial. Clin Oral Investig. 2020 Sep;24(9):3275-3280.Pubmed PMID: 31955271.
- [45]. Samuel SR. Can 5-year-olds sensibly self-report the impact of developmental enamel defects on their quality of life? Int J Paediatr Dent. 2021 Mar;31(2):285-286.Pubmed PMID: 32416620.
- [46]. R H, Ramani P, Ramanathan A, R JM, S G, Ramasubramanian A, et al. CYP2 C9 polymorphism among patients with oral squamous cell carcinoma and its role in altering the metabolism of benzo[a]pyrene. Oral Surg Oral Med Oral Pathol Oral Radiol. 2020 Sep;130(3):306-312.Pubmed PMID: 32773350.
- [47]. Chandrasekar R, Chandrasekhar S, Sundari KKS, Ravi P. Development and validation of a formula for objective assessment of cervical vertebral bone age. Prog Orthod. 2020 Oct 12;21(1):38.Pubmed PMID: 33043408.
- [48]. Vijayashree Priyadharsini J, Smiline Girija AS, Paramasivam A. In silico analysis of virulence genes in an emerging dental pathogen A. baumannii and related species. Arch Oral Biol. 2018 Oct;94:93-98.Pubmed PMID: 30015217.