

## International Journal of Dentistry and Oral Science (IJDOS) ISSN: 2377-8075

# Regenerative Treatment Of An Immature Non Vital Permanent Incisor Using Cgf - A Case Report

Research Article

Nivedhitha1\*, Sneha Pai2

<sup>1</sup>Professor and Head, Department of Conservative Dentistry and Endodontics, Saveetha Dental College and Hospitals, Saveetha Institute of Medical and Technical Sciences, Saveetha University 162, Poonamallee High Road, Chennai 600077, Tamilnadu, India. <sup>2</sup>Department of Conservative Dentistry & Endodontics, Saveetha Dental College and Hospitals, Saveetha Institute of Medical and Technical Sciences, Saveetha University, Chennai, India.

#### Abstract

**Introduction:** With the importance being given to conservative endodontic treatment, pulp revascularisation has received maximum attention as it provides promising results in immature teeth and can be practiced as an alternative to the conventional apexification procedure. This case report highlights the use of concentrated growth factor (CGF), an autologous platelet concentrate as an effective material in the healing of the bony defect as well as regeneration of the immature tooth. **Symptoms Of The Patient and Clinical Findings:** This report discusses the case of a 24 year old male patient who reported with discoloration and occasional pain in the upper anterior tooth.

**Diagnosis and Intervention:** It was diagnosed with open apex in 21 and apical periodontitis in 21 and 22. Revascularisation therapy was planned with the use of CGF as a scaffold.

Keywords: Open Apex; Immature Tooth; Triple Antibiotic Paste; Revascularisation; Concentrated Growth Factor.

## Introduction

Regenerative endodontics refers to biologically based procedures that are designed to regenerate dentin, root structure as well as cells of the pulp dentin complex [1]. Traditionally root canal treatment is planned for cases of irreversible pulpitis or apical periodontitis, which not only results in complete removal of pulp but also loss of proprioception along with cessation of root development in young patients [2, 3]. Moreover, it is difficult to achieve apical seal with root canal treatment in open apex cases. In the recent past, apexification was used for the treatment of open apex cases which increased the risk of root fracture and failed to promote root development as well [4]. To overcome all these drawbacks, regenerative endodontic treatment came in to practice. Regenerative endodontics requires three components-scaffolds, stem cells and growth factors [5]. Commonly used natural scaffolds include platelet concentrates that serve as a source of platelets, which on breakdown release excessive growth factors that are believed to cause stem cell mobilization, proliferation and differentiation resulting in rapid healing and regeneration [6].

Previously our team has a rich experience in working on various research projects across multiple disciplines [7-21] Now the growing trend in this area motivated us to pursue this project.

In this case report CGF is used as a scaffold which is a second generation platelet concentrate prepared from autologous blood sample using a special centrifuge which results in the formation of a denser fibrin matrix containing excessive growth factors [22,

#### \*Corresponding Author:

Nivedhitha,

Professor and Head, Department of Conservative Dentistry and Endodontics, Saveetha Dental College and Hospitals, Saveetha Institute of Medical and Technical Sciences, Saveetha University 162, Poonamallee High Road, Chennai 600077, Tamilnadu, India. Tel: +919840912367

Email Id: nivedhitha@saveetha.com

**Received:** May 05, 2021 **Accepted:** May 28, 2021 **Published:** May 30, 2021

Citation: Nivedhitha, Sneha Pai. Regenerative Treatment Of An Immature Non Vital Permanent Incisor Using Cgf - A Case Report. Int J Dentistry Oral Sci. 2021;08(05):2586-2590. doi: http://dx.doi.org/10.19070/2377-8075-21000506

Copyright: Nivedhitha<sup>©</sup>2021. This is an open-access article distributed under the terms of the Creative Commons Attribution License, which permits unrestricted use, distribution and reproduction in any medium, provided the original author and source are credited.

23].

#### De-identified patient specific information and chief complaint:

A 23 year old male patient reported to the department with the complaint of discoloration and occasional pain in the upper front teeth for 2 months.

#### Past History and Interventions:

Past dental history revealed a road traffic accident 10 years ago which involved the upper front teeth. The patient had not visited the dentist then as the teeth were asymptomatic. Patient developed pain in the upper front teeth a year ago during which treatment was initiated but left incomplete.

## **Clinical Examination:**

Extraoral examination did not show any growth or swelling. On intra oral examination, discoloration was seen in 11 and 12 with mild tenderness to percussion (Figure 1). Access cavity preparation was seen with respect to 11 and 12. Electric pulp test showed no response in 11 and 12.

#### **Radiographic Examination:**

Radiographic examination revealed periapical radiolucency involving 11 and 12. Open apex was seen in 12 with Cvek Stage II of root development (Figure 2). CBCT was taken to evaluate the dimension of the open apex which was noted to be 3.06mm (Figure 3). A diagnosis of Ellis Class IV trauma in 11 and 12 showing apical periodontitis with open apex in 12 (Cvek's Stage II of Root Development) was given. Non surgical root canal therapy was planned for 11 and revascularization for 12.

Patient's consent was taken before starting the procedure.

## **Therapeutic Intervention**

**Diagnosis:** 

In the first appointment, access was reestablished under local anesthesia and rubber dam isolation. Working length was determined. The canal of 12 was disinfected with 20ml of 1.5% of sodium hypochlorite followed by saline using side vented needles inserted 1 mm short of the apex. The canal was dried with paper points and calcium hydroxide was placed as an intracanal medicament. The access was closed with zinc oxide eugenol. The canal of 11 was disinfected with 3% sodium hypochlorite and cleaning and shaping was done upto file no 50. Intracanal calcium hydroxide was placed and temporary restoration of zinc oxide was given.

The patient was recalled after 1 week for the second appointment. On examination, 12 was symptomatic. The access to 12 was reestablished and discharge was seen from the canal. The disinfection protocol followed in the first appointment was repeated and intracanal calcium hydroxide was placed followed by temporary restoration with zinc oxide eugenol. For 11, the intracanal medicament was washed away using saline and the canal was obturated with lateral condensation technique using resin sealer.

Patient was recalled after a week for the third appointment. Examination revealed asymptomatic 12. The tooth was anesthetized

## Figure 1. Pre operative clinical photograph.

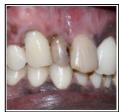

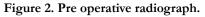

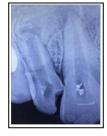

Figure 3. Pre operative CBCT.

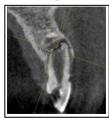

with local anesthetic without vasoconstrictor, the tooth was isolated and the access was established. Canal was irrigated with saline to wash off the calcium hydroxide followed by irrigation with 20ml of 17% EDTA. The canal was dried with paper points. Bleeding was induced in the canal by over instrumentation with 35 no. K file (Figure 4). Meanwhile the patient's blood was collected for the preparation of CGF. After CGF was prepared in Medifuge, it was cut in to pieces and packed into the canal (Figure 5). White MTA was mixed and used as a barrier over the CGF. Radiograph was taken to assess the level of MTA followed by restoration of the access with glass ionomer cement (figure 6).

#### Follow up:

The patient was followed up at 3, 6 and 12 months. Intraoral radiographs were studied at 3 and 6 months intervals in anticipation of a successful regenerative procedure. 1 year follow up using radiograph showed no evident apical closure while CBCT showed formation of an apical barrier at the end with the apical diameter reduced to 2.18mm indicating success of regenerative procedure (Figure 7,8).

#### Figure 4. Bleeding induced in the root canal by overinstrumentation.

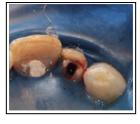

Figure 5. Placement of CGF within the root canal.

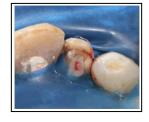

Figure 6. Post operative radiograph.

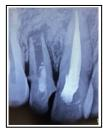

Figure 7. 1 year follow up radiograph.

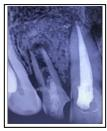

Figure 8. 1 year follow up CBCT.

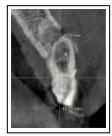

#### Discussion

It is difficult to treat immature teeth showing pulp necrosis and apical periodontitis due to the thin root canal walls and open apices [24]. To overcome such a problem, regenerative endodontic treatment was adopted that followed the principles of cell homing. This required the presence of a scaffold and the right concentration of growth factors. It has been reported earlier that bleeding induced for revascularization would help in stem cell migration from the apex along with platelet degradation to release growth factors. Since the concentration and composition of cells within the fibrin clot cannot be controlled, the outcome would also remain unpredictable. To have an optimum microenvironment for pulp regeneration, autologous platelet concentrate CGF was used in this case that served the source of sufficient quantity of growth factors for the regeneration process. The limitation of this process is that spatial and temporal release of growth factors cannot be controlled and the healing process would be more of a repair than regeneration [25-27].

For this case, the CGF was prepared using Medifuge which is an equipment with an in-built rotational speed, time and centrifugation protocol needed for the synthesis of CGF. The programme is designed such that the CGF synthesized is stronger with excess growth factors.

The most commonly used materials as scaffolds are PRF and CGF [28, 29]. CGF is preferred as it provides a stronger and thicker matrix with excess growth factors. The strong three dimensional network of fibrin provides slow release of growth factors [23]. A study conducted by Park et al shows more fibres per unit area in the fibrin matrix obtained from CGF when compared to PRF [30].

For regeneration to take place, the migration of stem cells is necessary. These stem cells are believed to reside in the apical papilla which is the source of odontoblasts during root development. The SCAP proliferates faster than the dental pulp stem cells and are believed to regenerate into dentin pulp complexes [31-34]. CGF is believed to stimulate the proliferation of SCAP by its abundant release of growth factors [24]. Yu B et al have also reported osteogenic differentiation of periodontal ligament stem cells by CGF [35]. Apart from providing a bundant growth factors, CGF also significantly improves proliferation, migration and differentiation of SCAP.

Our institution is passionate about high quality evidence based research and has excelled in various fields [36-46].

#### Conclusion

Looking in to the favorable effects of CGF as given in the literature, it can be used for more predictable periapical healing and regeneration of pulp dentin complexes. Due to the lack of highest evidence of success of CGF in regenerative endodontic procedures, further randomized controlled trials have to be conducted to understand the risks and benefits of such procedures.

## **Informed Consent**

The patient was informed of the treatment protocol and was ex-

plained about the probable outcomes of this procedure. Patient's consent was taken before initiating the treatment.

## References

- Murray PE, Garcia-Godoy F, Hargreaves KM. Regenerative endodontics: a review of current status and a call for action. J Endod. 2007 Apr;33(4):377-90. Pubmed PMID: 17368324.
- [2]. Randow K, Glantz PO. On cantilever loading of vital and non-vital teeth. An experimental clinical study. Acta Odontol Scand. 1986 Oct;44(5):271-7. Pubmed PMID: 3544657.
- [3]. Xu Q, Li Z. Regenerative Endodontic Treatment of a Maxillary Mature Premolar. Case Rep Dent. 2018 Jan 18;2018:5234136. Pubmed PMID: 29581901.
- [4]. Witherspoon DE, Small JC, Regan JD, Nunn M. Retrospective analysis of open apex teeth obturated with mineral trioxide aggregate. J Endod. 2008 Oct;34(10):1171-6. Pubmed PMID: 18793914.
- [5]. Hargreaves KM. Cohen's Pathways of the Pulp Expert Consult. 10th.
- [6]. Fioravanti C, Frustaci I, Armellin E, Condò R, Arcuri C, Cerroni L. Autologous blood preparations rich in platelets, fibrin and growth factors. Oral Implantol (Rome). 2016 Jul 23;8(4):96-113. Pubmed PMID: 28042422.
- [7]. Govindaraju L, Gurunathan D. Effectiveness of Chewable Tooth Brush in Children-A Prospective Clinical Study. J Clin Diagn Res. 2017 Mar;11(3):ZC31-ZC34. Pubmed PMID: 28511505.
- [8]. Christabel A, Anantanarayanan P, Subash P, Soh CL, Ramanathan M, Muthusekhar MR, et al. Comparison of pterygomaxillary dysjunction with tuberosity separation in isolated Le Fort I osteotomies: a prospective, multi-centre, triple-blind, randomized controlled trial. Int J Oral Maxillofac Surg. 2016 Feb;45(2):180-5. Pubmed PMID: 26338075.
- [9]. Soh CL, Narayanan V. Quality of life assessment in patients with dentofacial deformity undergoing orthognathic surgery--a systematic review. Int J Oral Maxillofac Surg. 2013 Aug;42(8):974-80. Pubmed PMID: 23702370.
- [10]. Mehta M, Deeksha, Tewari D, Gupta G, Awasthi R, Singh H, et al. Oligonucleotide therapy: An emerging focus area for drug delivery in chronic inflammatory respiratory diseases. Chem Biol Interact. 2019 Aug 1;308:206-215. Pubmed PMID: 31136735.
- [11]. Ezhilarasan D, Apoorva VS, Ashok Vardhan N. Syzygium cumini extract induced reactive oxygen species-mediated apoptosis in human oral squamous carcinoma cells. J Oral Pathol Med. 2019 Feb;48(2):115-121. Pubmed PMID: 30451321.
- [12]. Campeau PM, Kasperaviciute D, Lu JT, Burrage LC, Kim C, Hori M, et al. The genetic basis of DOORS syndrome: an exome-sequencing study. Lancet Neurol. 2014 Jan;13(1):44-58. Pubmed PMID: 24291220.
- [13]. Sneha S. Knowledge and awareness regarding antibiotic prophylaxis for infective endocarditis among undergraduate dental students. Asian Journal of Pharmaceutical and Clinical Research. 2016 Oct 1:154-9.
- [14]. Christabel SL, Gurunathan D. Prevalence of type of frenal attachment and morphology of frenum in children, Chennai, Tamil Nadu. World J Dent. 2015 Oct;6(4):203-7.
- [15]. Kumar S, Rahman RE. Knowledge, awareness, and practices regarding biomedical waste management among undergraduate dental students. Asian Journal of Pharmaceutical and Clinical Research. 2017;10(8):341.
- [16]. Sridharan G, Ramani P, Patankar S. Serum metabolomics in oral leukoplakia and oral squamous cell carcinoma. J Cancer Res Ther. 2017 Jul-Sep;13(3):556-561. Pubmed PMID: 28862226.
- [17]. Ramesh A, Varghese SS, Doraiswamy JN, Malaiappan S. Herbs as an antioxidant arsenal for periodontal diseases. J Intercult Ethnopharmacol. 2016 Jan 27;5(1):92-6. Pubmed PMID: 27069730.
- [18]. Thamaraiselvan M, Elavarasu S, Thangakumaran S, Gadagi JS, Arthie T. Comparative clinical evaluation of coronally advanced flap with or without platelet rich fibrin membrane in the treatment of isolated gingival recession. J Indian Soc Periodontol. 2015 Jan-Feb;19(1):66-71. Pubmed PMID: 25810596.
- [19]. Thangaraj SV, Shyamsundar V, Krishnamurthy A, Ramani P, Ganesan K, Muthuswami M, et al. Molecular Portrait of Oral Tongue Squamous Cell Carcinoma Shown by Integrative Meta-Analysis of Expression Profiles with Validations. PLoS One. 2016 Jun 9;11(6):e0156582. Pubmed PMID: 27280700.
- [20]. Ponnulakshmi R, Shyamaladevi B, Vijayalakshmi P, Selvaraj J. In silico and in vivo analysis to identify the antidiabetic activity of beta sitosterol in adipose tissue of high fat diet and sucrose induced type-2 diabetic experimental rats. Toxicol Mech Methods. 2019 May;29(4):276-290. Pubmed PMID: 30461321.
- [21]. Ramakrishnan M, Bhurki M. Fluoride, Fluoridated Toothpaste Efficacy And Its Safety In Children-Review. International Journal of Pharmaceutical Re-

search. 2018 Oct 1;10(04):109-14.

- [22]. Kshirsagar JT, Rubine S. Innovation in regeneration–Concentrated growth factor. International Journal of Applied Dental Sciences. 2017;3(2):206-8.
- [23]. Malli Sureshbabu N, Selvarasu K, V JK, Nandakumar M, Selvam D. Concentrated Growth Factors as an Ingenious Biomaterial in Regeneration of Bony Defects after Periapical Surgery: A Report of Two Cases. Case Rep Dent. 2019 Jan 22;2019:7046203. Pubmed PMID: 30805222.
- [24]. Hong S, Chen W, Jiang B. A Comparative Evaluation of Concentrated Growth Factor and Platelet-rich Fibrin on the Proliferation, Migration, and Differentiation of Human Stem Cells of the Apical Papilla. J Endod. 2018 Jun;44(6):977-983. Pubmed PMID: 29703620.
- [25]. Kim JY, Xin X, Moioli EK, Chung J, Lee CH, Chen M, et al. Regeneration of dental-pulp-like tissue by chemotaxis-induced cell homing. Tissue Eng Part A. 2010 Oct;16(10):3023-31. Pubmed PMID: 20486799.
- [26]. Nosrat A, Homayounfar N, Oloomi K. Drawbacks and unfavorable outcomes of regenerative endodontic treatments of necrotic immature teeth: a literature review and report of a case. J Endod. 2012 Oct;38(10):1428-34. Pubmed PMID: 22980193.
- [27]. Kallar S, Brar GS. Root canal revascularisation-A novel biological treatment concept. International Journal of Contemporary Dentistry. 2012 Aug 29;3(2).
- [28]. Hotwani K, Sharma K. Platelet rich fibrin a novel acumen into regenerative endodontic therapy. Restor Dent Endod. 2014 Feb;39(1):1-6. Pubmed PMID: 24516822.
- [29]. Jun H, Lei D, Qifang Y, Yuan X, Deqin Y. Effects of concentrated growth factors on the angiogenic properties of dental pulp cells and endothelial cells: an in vitro study. Braz Oral Res. 2018 Jun 11;32:e48. Pubmed PMID: 29898028.
- [30]. Park HC, Kim SG, Oh JS, You JS, Kim JS, Lim SC, et al. Early Bone Formation at a Femur Defect Using CGF and PRF Grafts in Adult Dogs: A Comparative Study. Implant Dent. 2016 Jun;25(3):387-93. Pubmed PMID: 27123893.
- [31]. Huang GT, Yamaza T, Shea LD, Djouad F, Kuhn NZ, Tuan RS, et al. Stem/ progenitor cell-mediated de novo regeneration of dental pulp with newly deposited continuous layer of dentin in an in vivo model. Tissue Eng Part A. 2010 Feb;16(2):605-15. Pubmed PMID: 19737072.
- [32]. Sonoyama W, Liu Y, Fang D, Yamaza T, Seo BM, Zhang C, et al. Mesenchymal stem cell-mediated functional tooth regeneration in swine. PLoS One. 2006 Dec 20;1(1):e79. Pubmed PMID: 17183711.
- [33]. Na S, Zhang H, Huang F, Wang W, Ding Y, Li D, et al. Regeneration of dental pulp/dentine complex with a three-dimensional and scaffold-free stemcell sheet-derived pellet. J Tissue Eng Regen Med. 2016 Mar;10(3):261-70. Pubmed PMID: 23365018.
- [34]. Honda H, Tamai N, Naka N, Yoshikawa H, Myoui A. Bone tissue engineering with bone marrow-derived stromal cells integrated with concentrated growth factor in Rattus norvegicus calvaria defect model. J Artif Organs. 2013 Sep;16(3):305-15. Pubmed PMID: 23700004.
- [35]. Yu B, Wang Z. Effect of concentrated growth factors on beagle periodontal

ligament stem cells in vitro. Mol Med Rep. 2014 Jan;9(1):235-42. Pubmed PMID: 24173502.

- [36]. Vijayashree Priyadharsini J. In silico validation of the non-antibiotic drugs acetaminophen and ibuprofen as antibacterial agents against red complex pathogens. J Periodontol. 2019 Dec;90(12):1441-1448. Pubmed PMID: 31257588.
- [37]. J PC, Marimuthu T, C K, Devadoss P, Kumar SM. Prevalence and measurement of anterior loop of the mandibular canal using CBCT: A cross sectional study. Clin Implant Dent Relat Res. 2018 Aug;20(4):531-534. Pubmed PMID: 29624863.
- [38]. Ramesh A, Varghese S, Jayakumar ND, Malaiappan S. Comparative estimation of sulfiredoxin levels between chronic periodontitis and healthy patients - A case-control study. J Periodontol. 2018 Oct;89(10):1241-1248. Pubmed PMID: 30044495.
- [39]. Ramadurai N, Gurunathan D, Samuel AV, Subramanian E, Rodrigues SJL. Effectiveness of 2% Articaine as an anesthetic agent in children: randomized controlled trial. Clin Oral Investig. 2019 Sep;23(9):3543-3550. Pubmed PMID: 30552590.
- [40]. Sridharan G, Ramani P, Patankar S, Vijayaraghavan R. Evaluation of salivary metabolomics in oral leukoplakia and oral squamous cell carcinoma. J Oral Pathol Med. 2019 Apr;48(4):299-306. Pubmed PMID: 30714209.
- [41]. Ezhilarasan D, Apoorva VS, Ashok Vardhan N. Syzygium cumini extract induced reactive oxygen species-mediated apoptosis in human oral squamous carcinoma cells. J Oral Pathol Med. 2019 Feb;48(2):115-121. Pubmed PMID: 30451321.
- [42]. Mathew MG, Samuel SR, Soni AJ, Roopa KB. Evaluation of adhesion of Streptococcus mutans, plaque accumulation on zirconia and stainless steel crowns, and surrounding gingival inflammation in primary molars: randomized controlled trial. Clin Oral Investig. 2020 Sep;24(9):3275-3280. Pubmed PMID: 31955271.
- [43]. Samuel SR. Can 5-year-olds sensibly self-report the impact of developmental enamel defects on their quality of life? Int J Paediatr Dent. 2021 Mar;31(2):285-286. Pubmed PMID: 32416620.
- [44]. R H, Ramani P, Ramanathan A, R JM, S G, Ramasubramanian A, et al. CYP2 C9 polymorphism among patients with oral squamous cell carcinoma and its role in altering the metabolism of benzo[a]pyrene. Oral Surg Oral Med Oral Pathol Oral Radiol. 2020 Sep;130(3):306-312. Pubmed PMID: 32773350.
- [45]. Chandrasekar R, Chandrasekhar S, Sundari KKS, Ravi P. Development and validation of a formula for objective assessment of cervical vertebral bone age. Prog Orthod. 2020 Oct 12;21(1):38. Pubmed PMID: 33043408.
- [46]. Vijayashree Priyadharsini J, Smiline Girija AS, Paramasivam A. In silico analysis of virulence genes in an emerging dental pathogen A. baumannii and related species. Arch Oral Biol. 2018 Oct;94:93-98. Pubmed PMID: 30015217.